

FIG. 1B

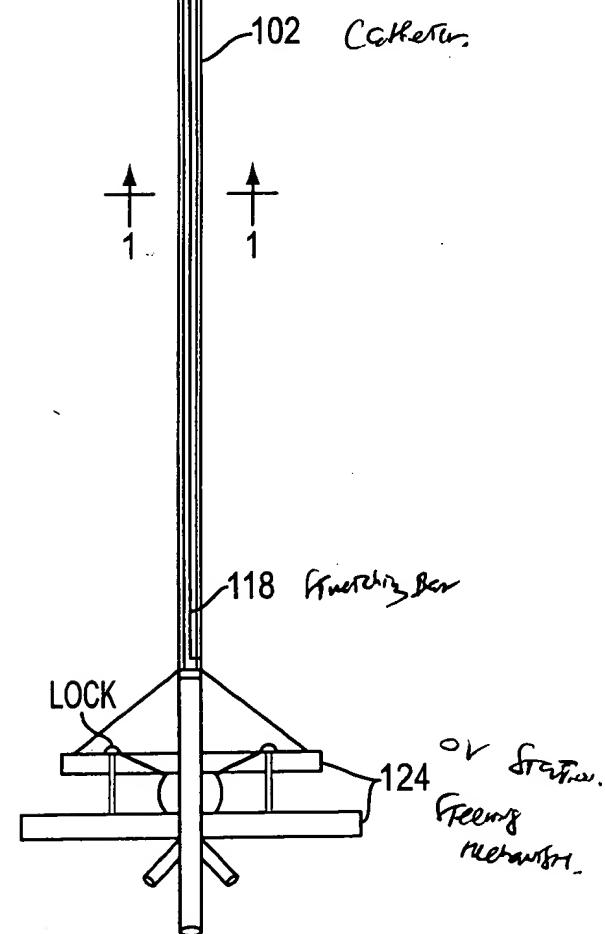

FIG. 1A

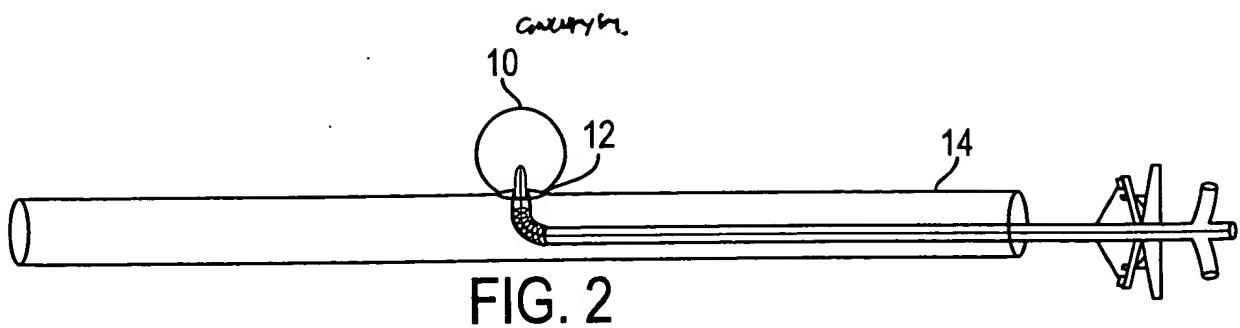

FIG. 2

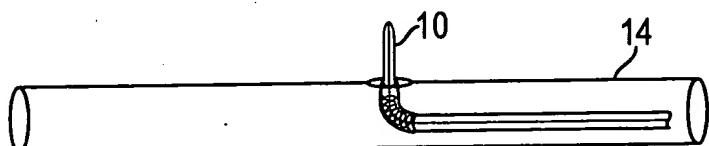

FIG. 3

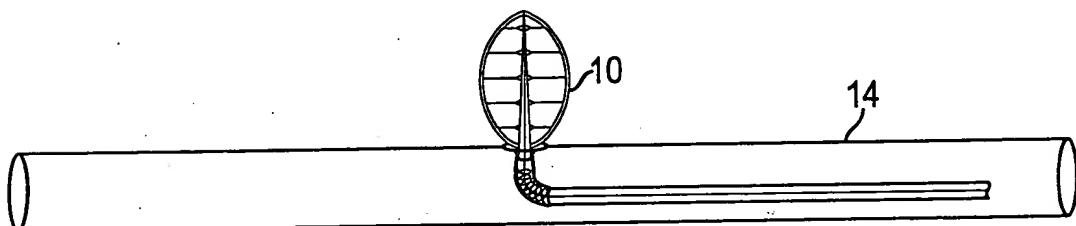

FIG. 4A

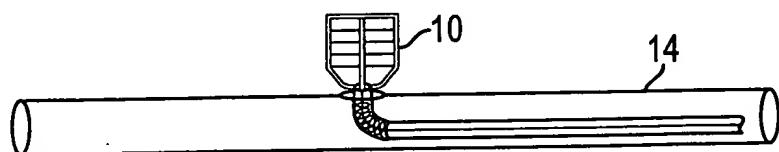

FIG. 4B



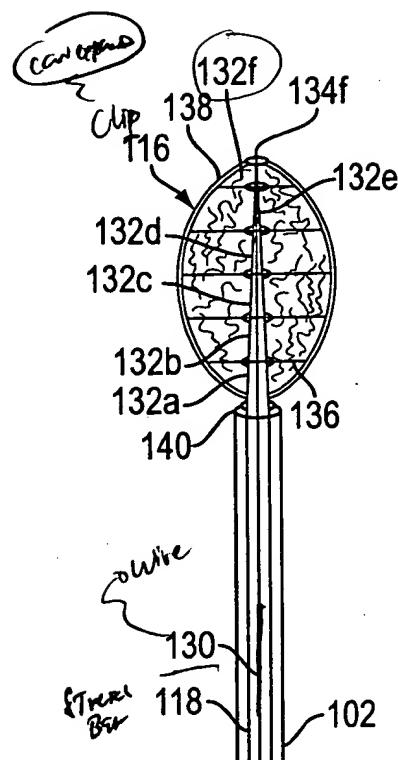

\* FIG. 5A

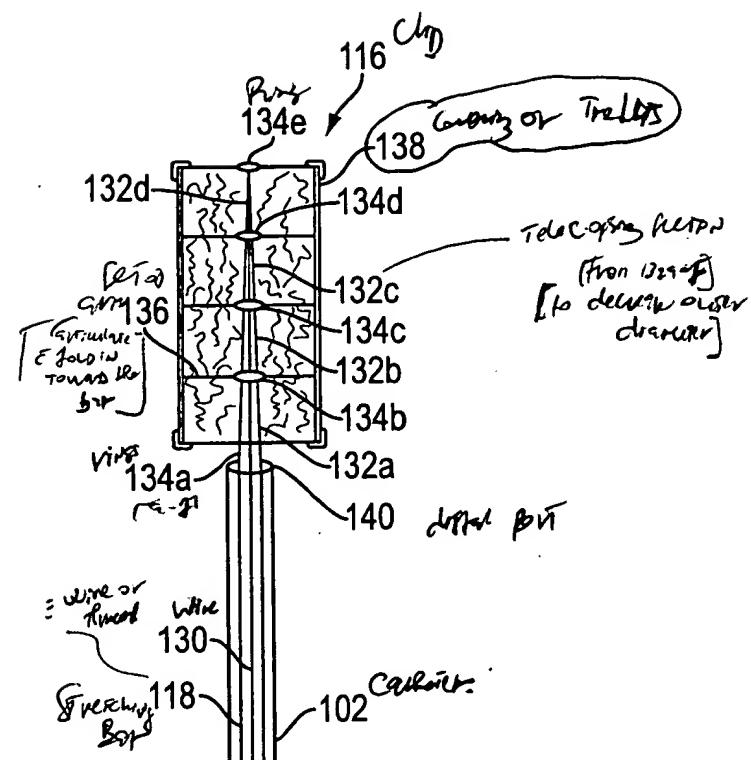

FIG. 5B \*

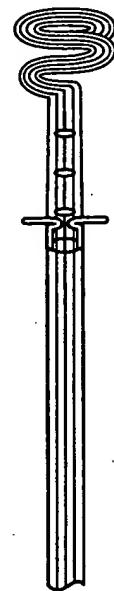

FIG. 6C

FIG. 6B

FIG. 6A

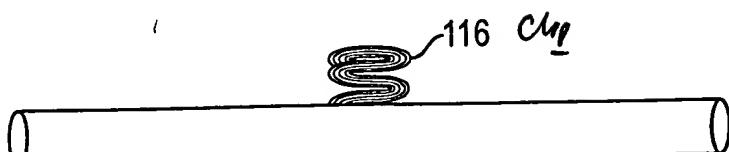

FIG. 7

[Vertical gathering after collapse.]



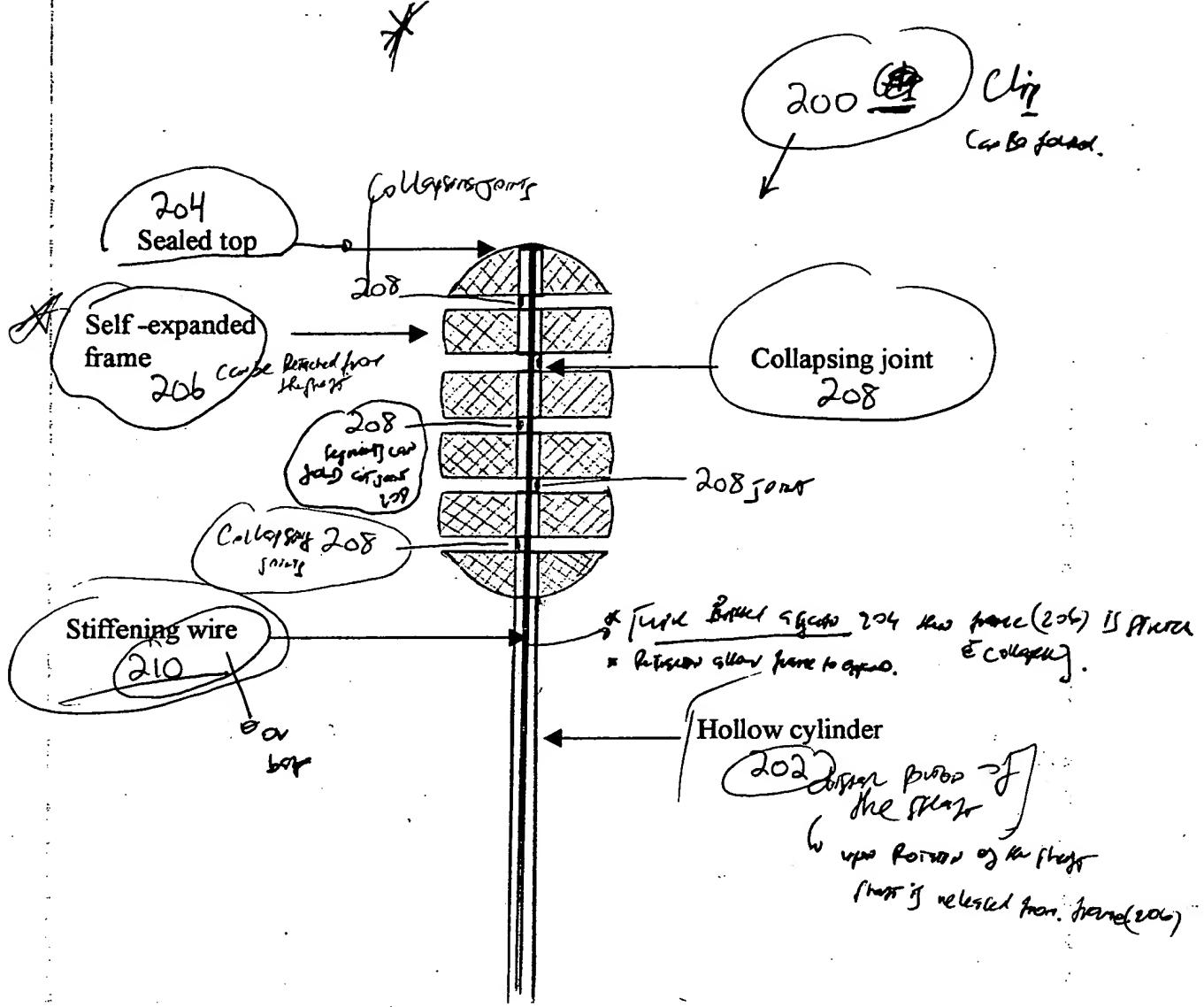

**FIG. 8**

[In a front] [Clip to tip an aneurysm or blood vessel]

**FIG. 9**



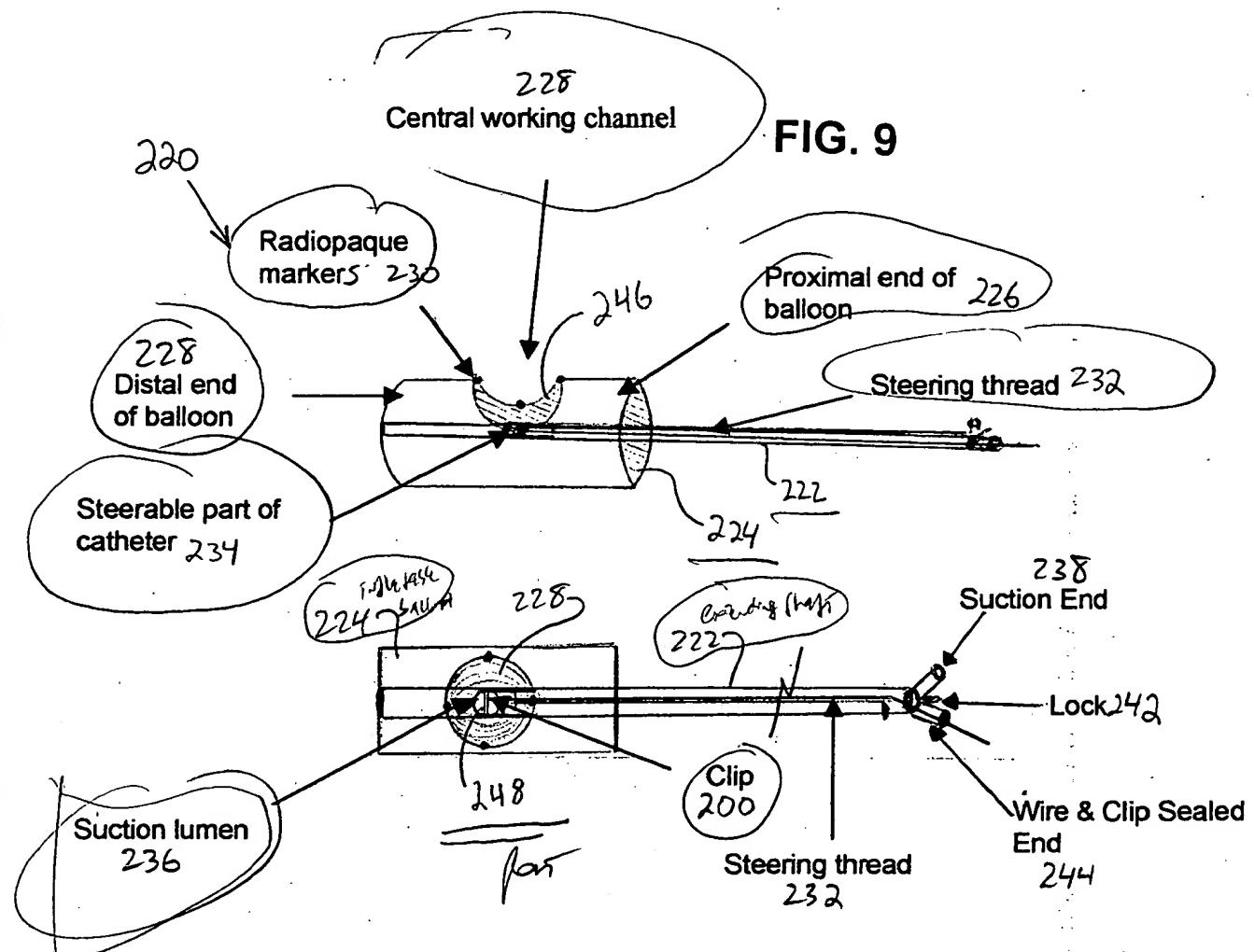

**FIG. 10**



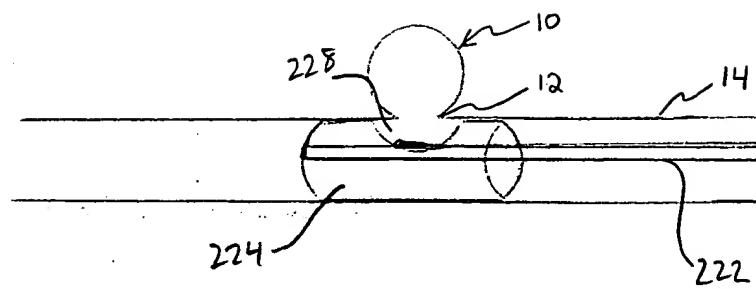

**FIG. 11**



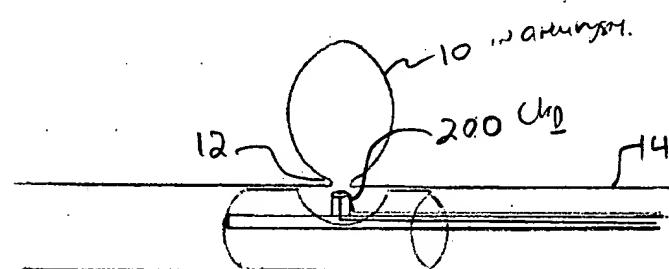

**FIG. 12**



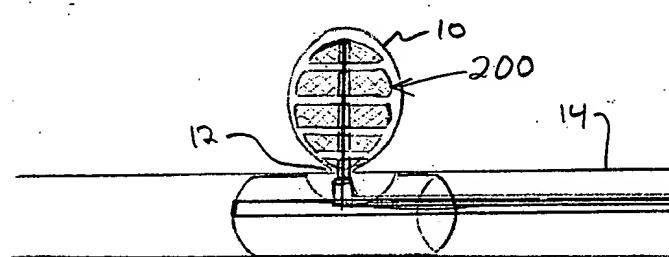

**FIG. 13**



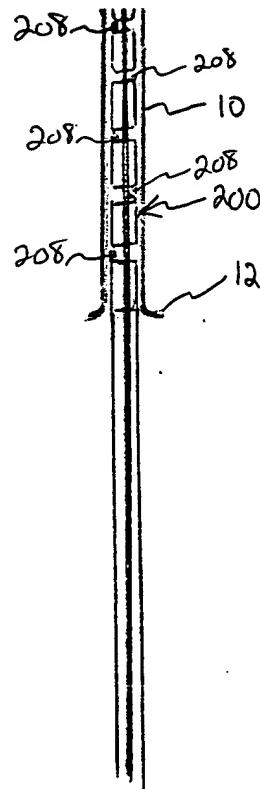

**FIG. 14**



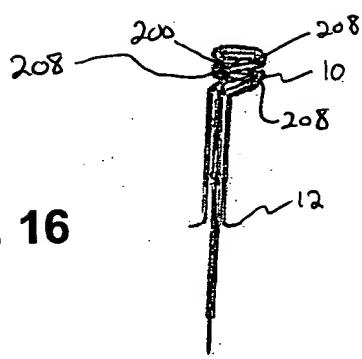

**FIG. 16**

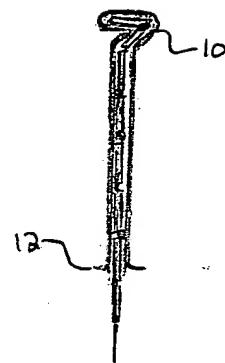

**FIG. 15**

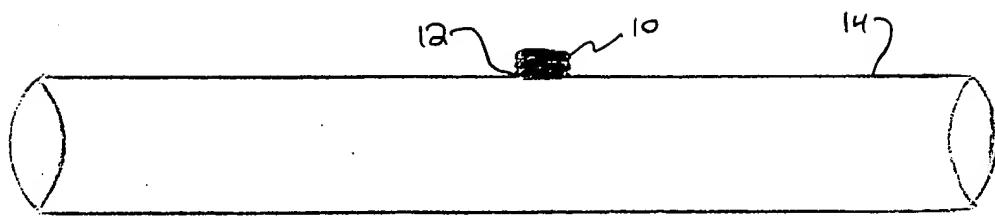

**FIG. 17**

**FIG. 18**

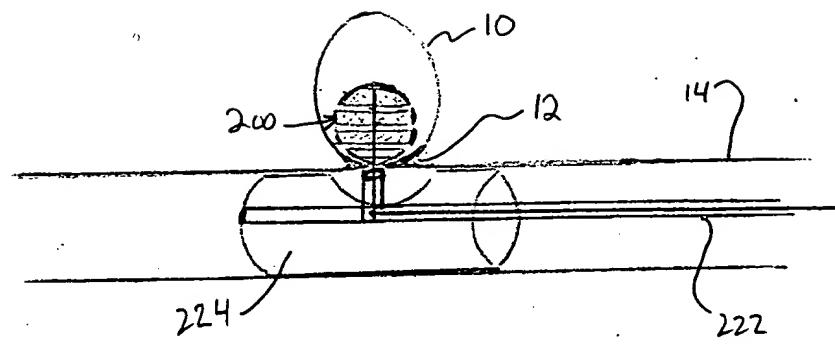

**FIG. 19**



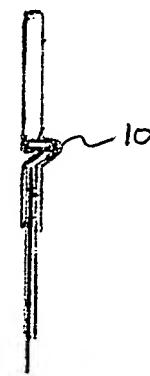

**FIG. 20**

**FIG. 21**

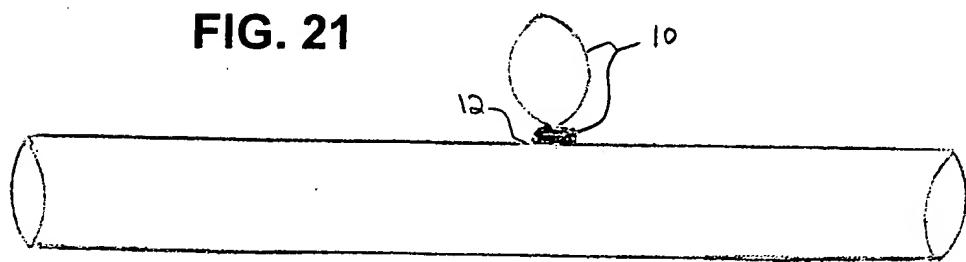

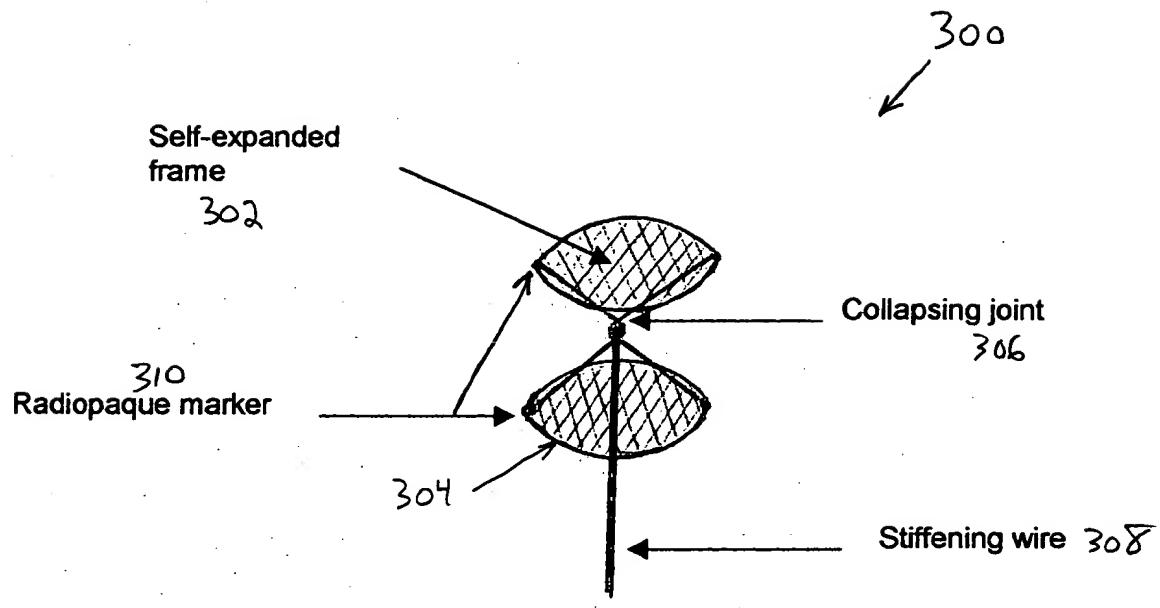

**FIG. 22**



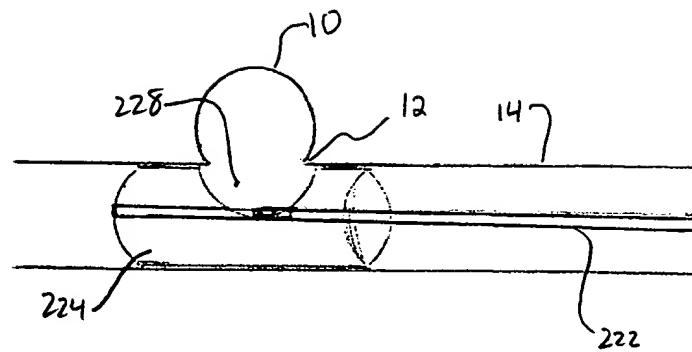

**FIG. 23**



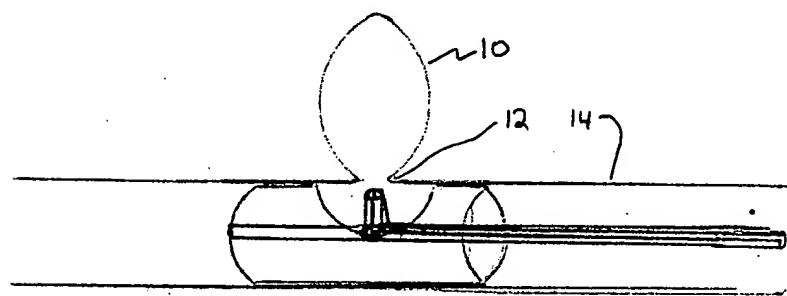

**FIG. 24**



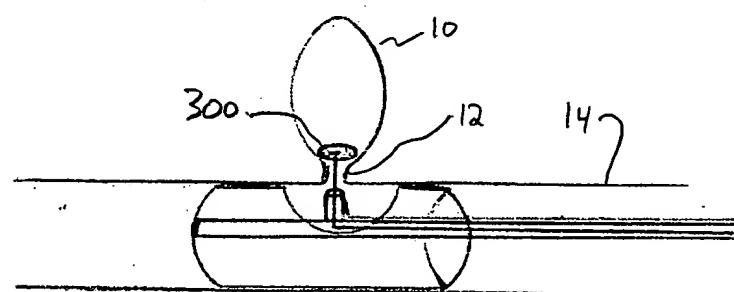

**FIG. 25**



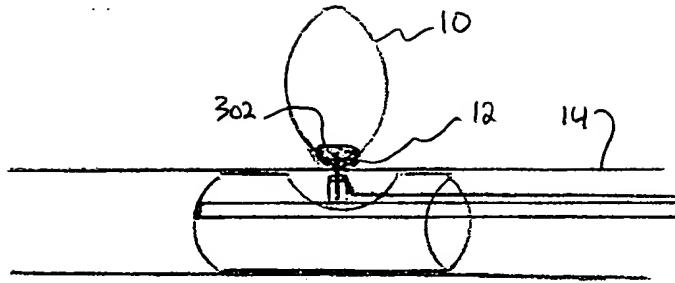

**FIG. 26**



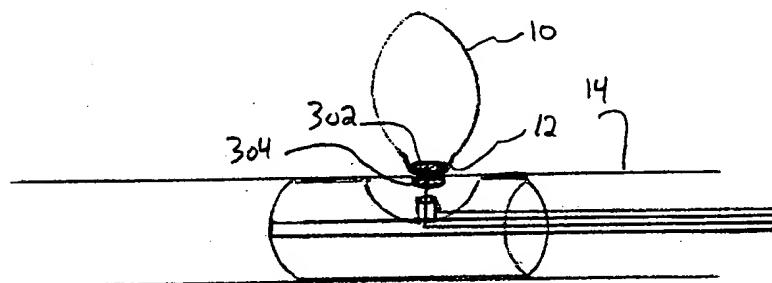

**FIG. 27**



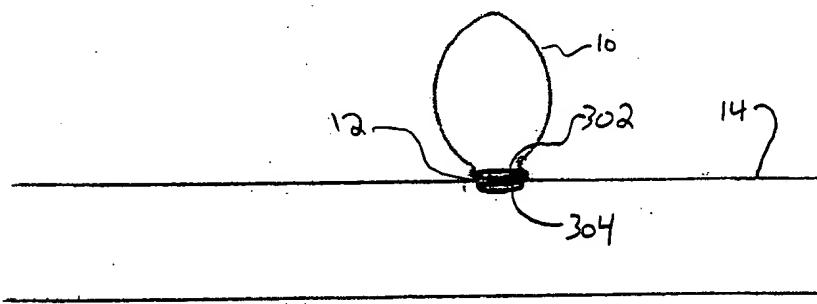

**FIG. 28**